



Unit : Downer Cow Syndrome
Lesson : 4

Other downers

Dr.S.Sivaraman M.V.Sc.,Ph.D

Assistant Professor

Dept of Clinics, Veterinary Clinical Complex,
VC &RI, Namakkal, Tamilnadu

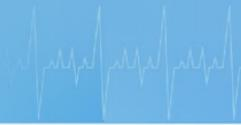

Bilateral abdominal distension (Hydroallantois)

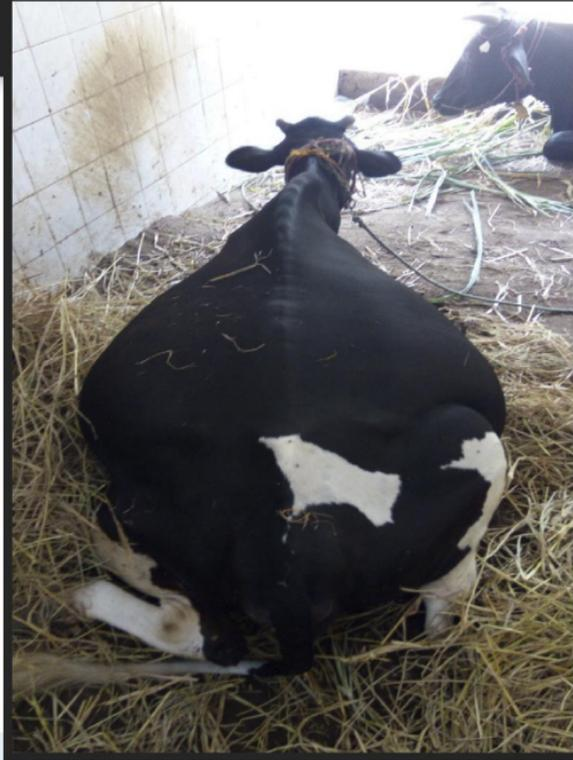

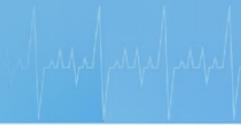

Abdomen Distension With Lateral Deviation Of Neck





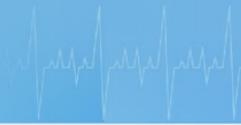

Abdominocentesis

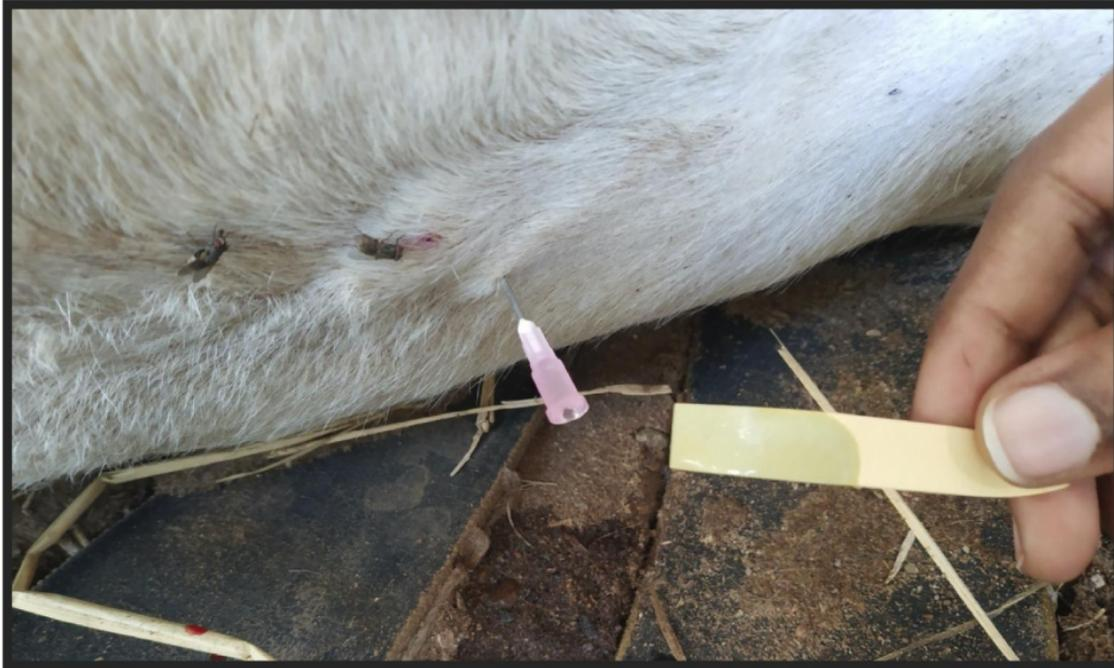

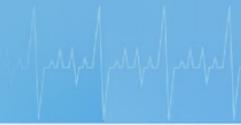

Abdominocentesis- Peritoneal Fluid



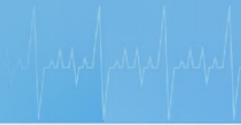

Ileus: Bilateral abdominal distension



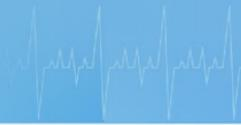

Acute abdomen



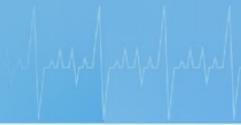

Ileus: Prolapse of the rectum

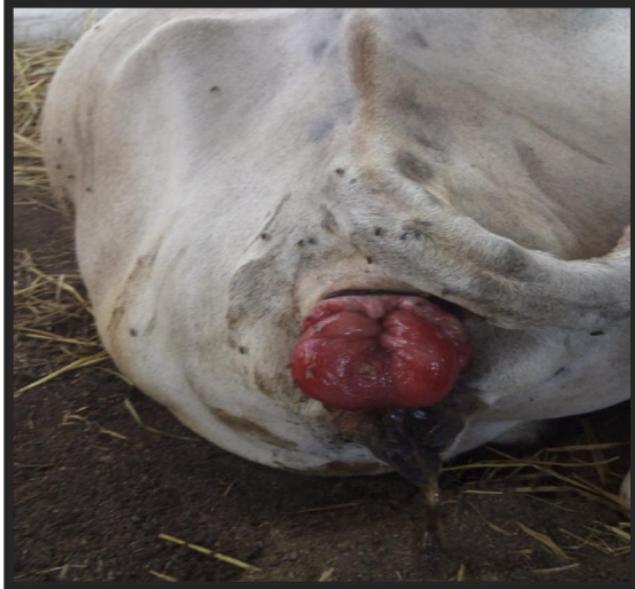



Intestinal obstruction

**Prolapse of
rectal mucosa**

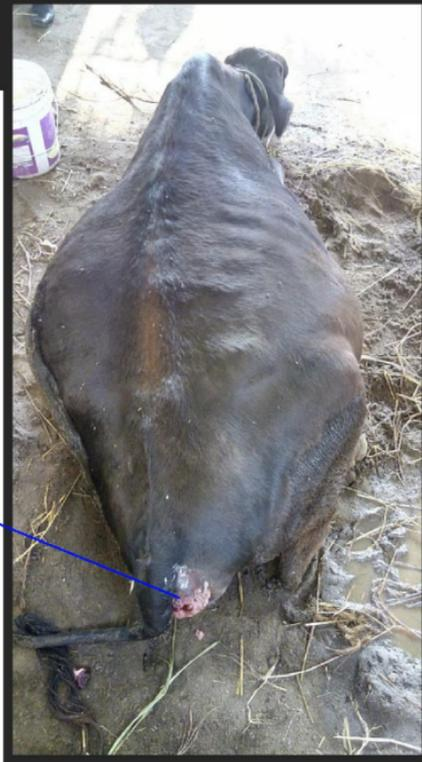



Prolapse of rectum- ileus

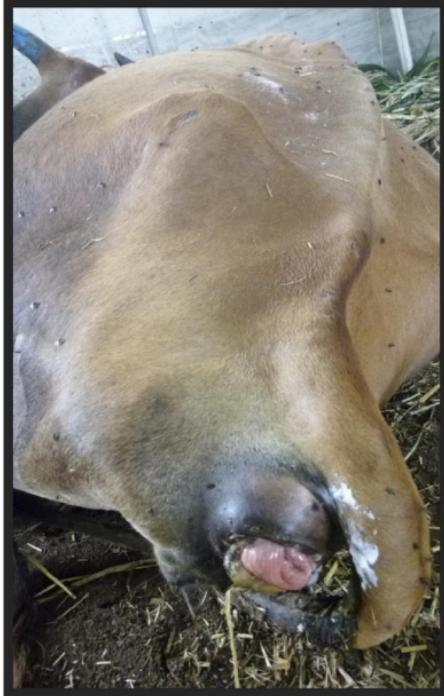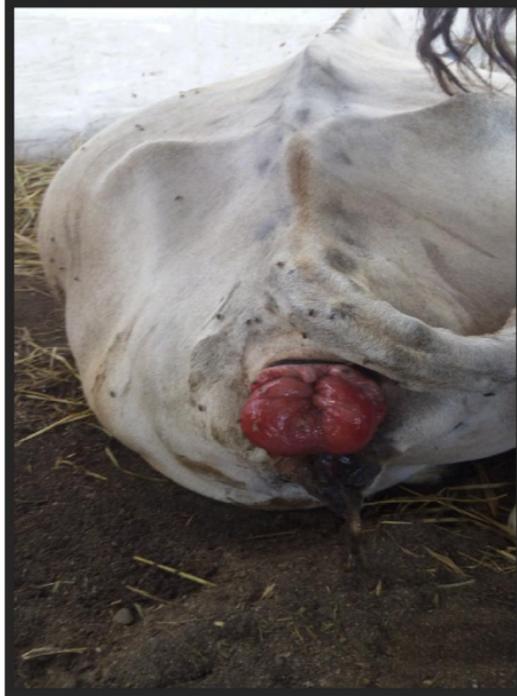

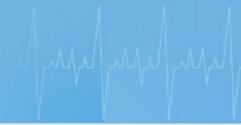

Dark Tarry Dung (Abomasal Ulcers)





Botulism





Botulism: Lateral Recumbency With Semi-circular Drawing Mark





Botulism: Ptyalism

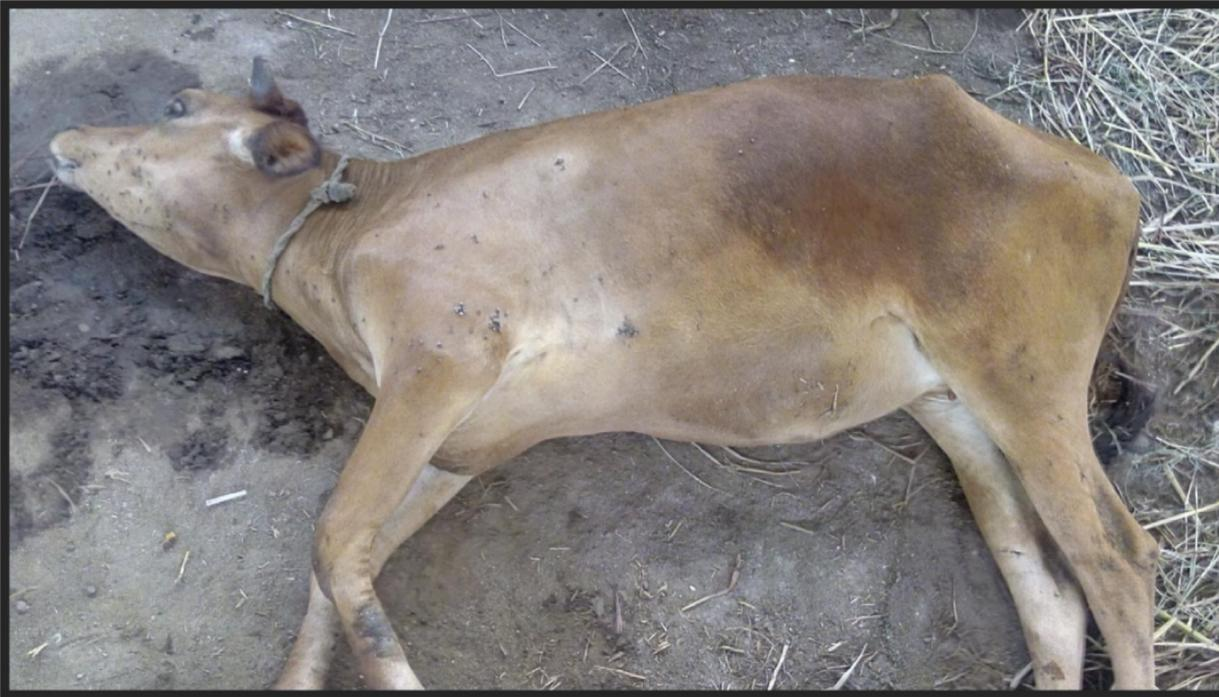



Ophisthotonus

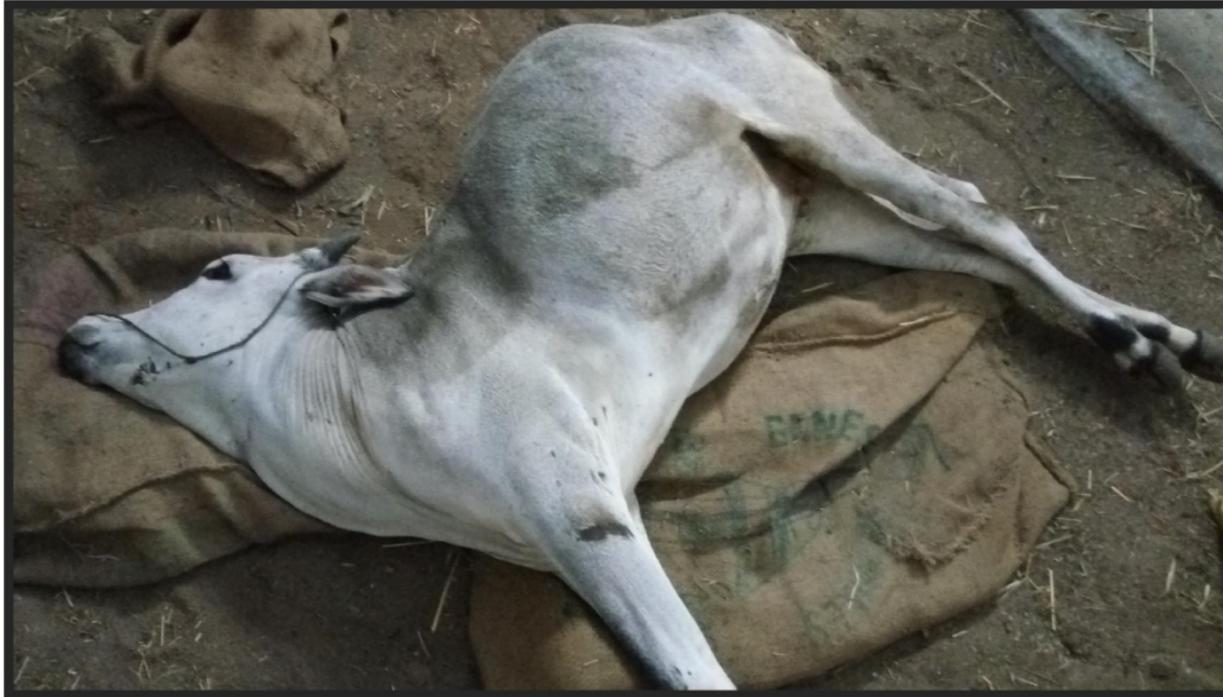



Septicemia Due To Gangrenous Mastitis

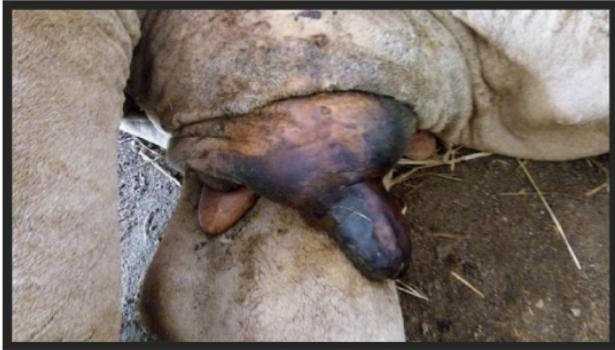

Gangrenous mastitis



Lateral recumbency



Thank you